UPPER LIMB ARTERIAL DOPPLER ULTRASOUND

Name:

Sonographer:

Relevant clinical history:.....
.....
.....



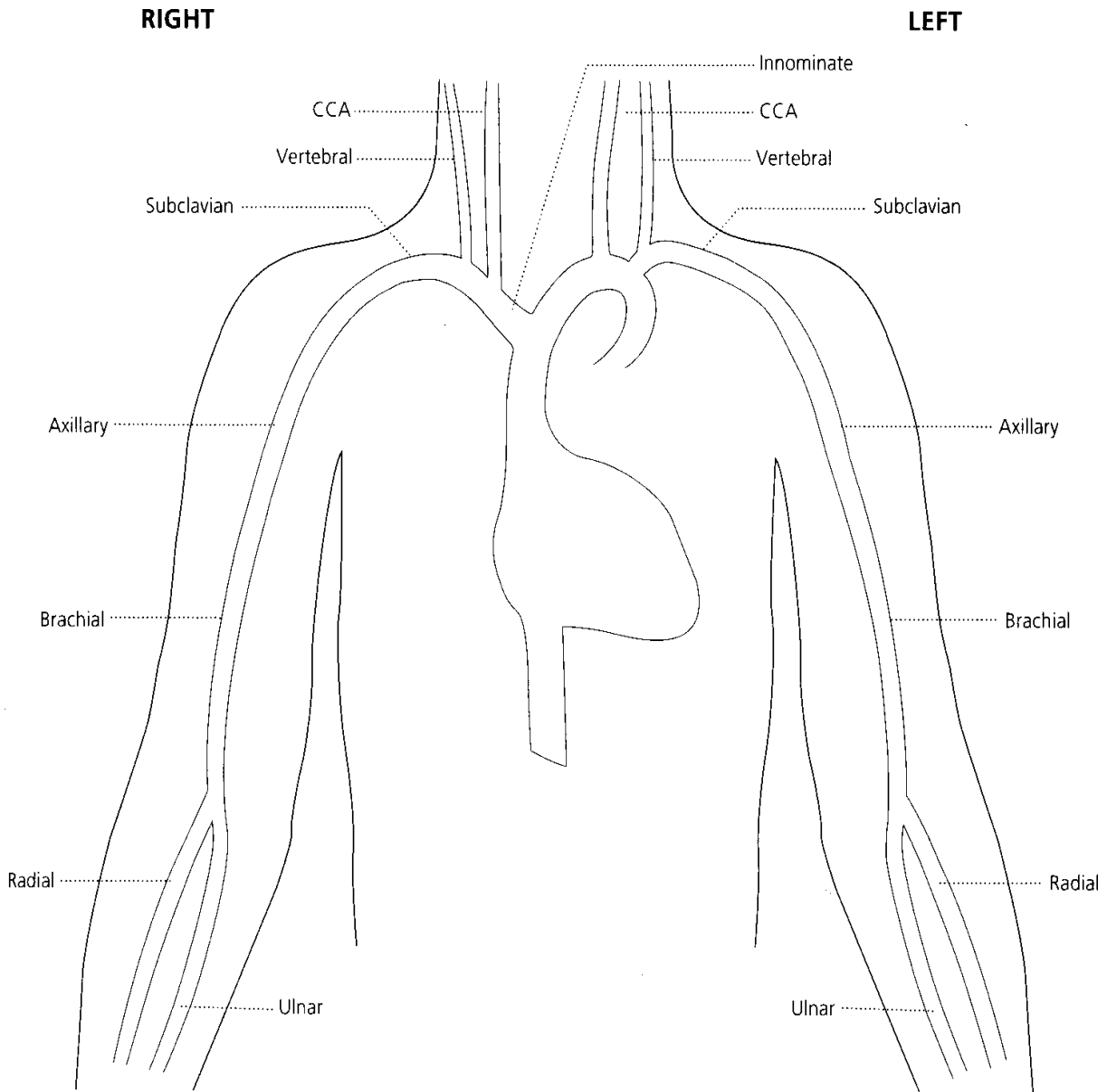

Comments:.....
.....
.....
.....
.....
.....
.....